academicJournals

Vol. 8(9), pp. 129-135, October 2016 DOI: 10.5897/JAHR2016.0382 Article Number: 78E8EE660787 ISSN 2141-2359 Copyright ©2016 Author(s) retain the copyright of this article http://www.academicjournals.org/JAHR

Journal of AIDS and HIV Research

Full Length Research Paper

Cytomegalovirus retinitis in HIV patients attending Eye/Uveitis clinic in Korle-Bu Teaching Hospital, Accra -Ghana

Ibrahim J.¹, Innocent A.^{2*}, Orish V. N.¹, Stephene A.³, Gladys F.³, Makafiu S.⁴, Aba Kwashie K.⁴, Sagoe K. W. C⁴, Amegan-Aho K.¹ and Adiku K. T.⁴

¹Department of Microbiology, School of Medicine University of Health and Allied Sciences, Ho Volta Region, Ghana. ²Department of Medical laboratory, School of Allied Health University of Health and Allied Sciences, Ho Volta Region, Ghana.

³Department of Surgery/Uveitis Clinic Korle-Bu University of Ghana Medical School, College of Health Sciences, University of Ghana, Accra, Ghana.

⁴Department of Microbiology, College of Health Sciences, University of Ghana Medical School, University of Ghana, Accra, Ghana.

Received 18 April, 2016; Accepted 30 August, 2016

Cytomegalovirus (CMV) retinitis is an ocular manifestation of human immunodeficiency virus (HIV) infection especially in individual with low CD4 cells count. In Ghana, a country where CMV infection is hyperendemic, there is no data of CMV retinitis among HIV positive persons. This work was conducted to evaluate the prevalence of CMV retinitis among HIV positive persons attending eye clinic in Korle-Bu Teaching Hospital. Eye swab and vitreous samples were collected from HIV positive patients with retinal inflammation. The samples were assayed for DNA of Herpes Simplex Virus, Varicella Zoster, Cytomegalovirus and Epstein - Barr virus by using qualitative polymerase chain reaction (PCR) (multiplex PCR) to detect the presence or absence of herpes viruses. Sixty-two patients had retinal inflammation from ophthalmoscopy out of the total 404 that came into the clinic during the study period from July, 2010 to April, 2011. Forty six of these were HIV positive. Only 3 (6.5%) HIV positive patients had their CD4 cell counts above 25 cells/µl. This is the first study to show the prevalence of CMV retinitis among HIV positive individual study to evaluate incidence and cumulative risk of CMV retinitis among HIV positive individual.

Key words: Cytomegalovirus, human immunodeficiency virus, Ghana, Korle-Bu, retinitis, CD4, ophthalmoscopy.

INTRODUCTION

Herpetic retinitis is a retinal inflammation caused by human herpes viruses namely; Herpes simplex type 1

*Corresponding author. E-mail: iafeke@uhas.edu.gh.

Author(s) agree that this article remain permanently open access under the terms of the <u>Creative Commons Attribution</u> <u>License 4.0 International License</u> and 2 (HSV1 and 2), Varicela Zoster virus (VZV), Epstein Bar virus (EBV) and Cytomegalovirus (CMV) (Guex-Crosier et al., 1997). CMV is mostly acquired during childhood and it remains latent for a long period until such a time when there is immunosuppression (Urwijitaroon et al., 1992; Liu et al., 1990). Its link with HIV/AIDS is well established. CMV is a common opportunistic infection in people with HIV/AIDS (Gallant et al., 1992). The common CMV manifestation in persons living with HIV is retinitis (Gallant et al., 1992), though there are possible extra ocular manifestations that can also be seen (Wallace and Hannah, 1987; Liestøl et al., 2002).

In developed countries, CMV retinitis was known to occur in approximately one third of AIDS patients and contributed to about 90% of HIV related blindness (Jabs et al., 1989; Yust et al., 2004). However, more recently because of the increased availability of highly active antiretroviral therapy (HAART). CMV retinitis is now a rare occurrence (Drew, 2003). In developing countries the true picture of the prevalence of CMV retinitis is not well known as most cases are not diagnosed (Heiden et al., 2007). Diagnosis is a big issue in resource limited countries as routine retinal examination is not performed in HIV patients, but is only done in eye clinics when they have eye complaints (Heiden et al., 2007; Resnikoff et al., 2012). Indirect ophthalmoscopy by an experienced clinician to examine the retina through a dilated pupil is the gold standard for diagnosis of CMV retinitis. This is often a challenge in resource limited countries as experience and /or necessary equipment to carry out this task is not available (Kestelyn, 1999).

Despite this diagnostic difficulty some data suggest a low prevalence of CMV retinitis in Africa, with crosssectional studies suggesting prevalence ranging from 0 to 8.5% (Katelyn, 1999). Another longitudinal study carried out in Togo which followed 200 patients over 20 months had an incidence rate of 21.4% (Balo, 1999). Aside the diagnostic difficulty probably being the cause of discrepancies in the prevalence recorded in various studies, the short duration from diagnosis to death can also play a role (Hodge et al., 2004) especially in cross sectional study which will obviously underestimate the cumulative risk of CMV retinitis.

The short duration of CMV retinitis and death in HIV/AIDS is due to the fact that CMV retinitis is reported to be linked to extreme immunosuppression seen as low CD4 count (Kuppermann et al., 1993). For years, the CD4 cell count proved a reliable predictor of the risk of ocular complications of HIV infection (Ghana AIDS 2016). Commission, According to Ghana AIDS Commission, the 2013 HIV sentinel survey reported 1.2% prevalence of HIV (Ghana AIDS Commission, 2016). There are about 189,931 adults leaving with HIV and about 7,826 deaths in the same period (Ghana AIDS Commission, 2016). However to the best of our knowledge there are no published data on ocular

manifestations of HIV or CMV retinitis in Ghana. This work tends to look at the prevalence of CMV retinitis in HIV patients attending eye clinic in Korle-Bu Teaching Hospital.

MATERIALS AND METHODS

Study area

This was a cross sectional study done in the Eye Clinic of Korle-Bu Teaching Hospital (KBTH) in the Greater Accra-Ghana. The KBTH is the largest teaching Hospital and major referral health facility in the country. The study was conducted from July, 2010 to April, 2011.

Study subjects

Patients with HIV between the ages of eighteen and seventy years attending the eye clinic and suspected to have any sign of peripheral necrotizing retinitis, and/or retinal arteritis on retinal examination by a specialist ophthalmologist were recruited for the study after informed consent had been obtained. Other relevant data such as CD4 cell counts and HIV status were retrieved from patients' folders to aid in analysis of data from the study subjects.

Ophthalmic evaluation

This included visual acuity (VA) testing by an ophthalmic nurse using Snellen's chart at a distance of 6 m. For patients who were unable to see the letters at the closest test distance, the following test sequence was used: count fingers (CF) at 1 m, hand movement (HM) at 1 m, light perception (LP) and no light perception (NLP). Best corrected Visual Acuity (BCVA) with spectacles was recorded when possible. Patients were examined by a specialist ophthalmologist and all equipment transported to the Fevers unit for the purpose of the study. External eye and anterior segment examinations were done using a slit lamp (Topcon ATE-600 serial number 800175, 2004, Germany). Ocular surface and intraocular pressures assessed were with the aid of florescein and amethocaine. A patient was considered to have uveitis if they had keratic precipitates, cells in the anterior chamber with flare, posterior synechaie, and sometimes vitreous cells. Fundus examination was done using direct ophthalmoscope through dilated pupils (using tropicamide 1%, and or cyclopentolate eye drops 1% with phenylephrine 2.5% eye drops) biomicroscopy with the slit lamp plus a + 90D lens, and indirect ophthalmoscope with +20D lenses. Patients were termed to have retinitis if they had pale or whitish retinal lesions with or without haemorrhages or vasculitis. Patients with retinitis and uveitis were sent to the main eye clinic where fundus photos were taken and vitreous tap done.

Sample collection

Under sterile condition, vitreous taps were done in the mini theatre. Uncontaminated vitreous humour was aspirated or tapped with a tuberculin syringe connected to the disposable needle. After tapping, the air in it was expelled carefully without causing aerosols and the needle was capped with a sterile rubber bung and sent to laboratory immediately. Approximately 100 μ l (0.1 ml) of vitreous humour sample was collected from each patient and stored at -20°C until use for PCR. Eye swabs were taken in patients who refused vitreous humour sample collection. Eye swabs were taken

 Table 1. Primers and predicted sizes of amplification.

Cat No. / ID No.	Sequence (5´- 3´)	Predicted product sizes (bp)
HSV-1:10336-022/ S5500A09	F: GCCAAGAAAAAGTACATCGGCGTCATC	292
HSV-1:10336-022/ S5500A10	R: TGAGGACAAAGTCCTGGATGTCCCTCT	292
VZV: 10336-022/ S5500A11	F: TCCGACATGCAGTCAATTTCAACGTC	161
VZV: 10336-022/ S5500A12	R: GGTCGGGTAGACGCTACCACTCGTTT	101
EBV: 10336-022/ S5500B01	F: CTTAGAATGGTGGCCGGGCTGTAAAAT	229
EBV: 10336-022/ S5500B02	R: ATCCAGTACGTCTTTGTGGAGCCCAAG	229
CMV: 10336-022/ S5500B03	F: GCGCGTACCGTTGAAAGAAAAGCATAA	131
CMV: 10336-022/ S5500B04	R: TGGGCACTCGGGTCTTCATCTCTTAC	131

with the aid of sterile swabs and transported in a viral transport medium. This was also stored at -20°C until use for PCR.

DNA extraction from the samples

DNA extraction from the samples was done using the high pure viral nucleic acid kit from Roche (Roche Diagnostics Deutschland GmbH). DNA was extracted according to the manufacturer's instructions. Briefly, about 200 μ l of the samples were lysed by incubation with binding buffer (supplemented with carrier RNA) and proteinase K at 72°C for 10 min. The nucleic acids present in the samples bind to the glass fibers pre-packed in the high pure filter tube during the DNA extraction process. Bound nucleic acids were washed with a special inhibitor removal buffer to get rid of PCR inhibitory contaminants. This was followed by washing of bound nucleic acids were recovered using elution buffer and stored at -70°C.

Multiplex PCR for four herpes viruses

The PCR reaction was directed at the detection of the genomic DNA of Herpes Viruses per the primer designs in Table 1.

Specific steps taken were as follow

DNA was amplified in a unit reaction of 50 μ l of a reaction mixture. The master mix included 50 mM MgCl₂ (Invitrogen), 10 × PCR buffer (Invitrogen), 10 mM dNTPs (Invitrogen), 5U Taq polymerase (Invitrogen), 15 to 24 nmol primers (Invitrogen) and extracted DNA as template- 5 μ l (Table 3). An aliquot of 45 μ l of master mix was despensed into 0.2 ml sterile PCR tubes and 5 μ l of template added to each tube. Sterile PCR water was used as negative control and HHV-6 control DNA from Advanced Biotechnologies Inc. (USA) was used as positive control. The sample was amplified through 40 cycles in a DNA thermal cycler with a 5 min hot start at 95°C, followed by 30 sec denaturation step at 94°C, 30 s annealing step at 55°C, 1 min elongation step at 72°C and a final extension at 72°C for 10 min.

Detection of amplified product for the mPCR

The amplified products with a 1 kb DNA marker (Invitrogen) were electrophoresed (100 V for 40 min) by agarose gel (2%w/v) stained

in 0.5 μ g/ml ethidium bromide. The fractionated bands were visualized under UV light and photographed for the records. The expected size for CMV positive amplification product was about 131 bp shown in Table 1.

Control

The PCR reaction was directed at the detection of the large tegument protein (LTP) gene in the SIE strain of the HHV-6. PCR Primers used were as follows:

SIE-1 5'GATCCGACGCCTACAAACAC3' SIE-2 5'TACCGCATCCTTGACATATTAC3'

Statistical analysis of data

Data was analyzed using Microsoft Access and Statistical Package for Social Sciences (SPSS) V12. Differential analysis of clinical data was done and various sample proportions were compared using 95% confidence interval.

Ethical consideration

The proposal was submitted to both the Ethical Committee of the College of Health Sciences and Institutional Review Board of Noguchi Memorial Institute for Medical Research for approval. Ethical approval number NMIR-IRB CPN 061/11-12. Written informed consent was obtained from subjects before collection of sample.

RESULTS

Figure 1 shows that a total of 404 patients attended the eye clinic during the study period from July, 2010 to April, 2011. Sixty two patients were discovered to have some form of retinal inflammation from retinal examination by the ophthalmologist. Forty six of these patients were HIV positive and sixteen were HIV negative. PCR analysis detected CMV DNA from three HIV positive patients (6.5%) (Figure 2) while no DNA for EBV and HSV were detected. Table 2 shows the characteristics of the 62

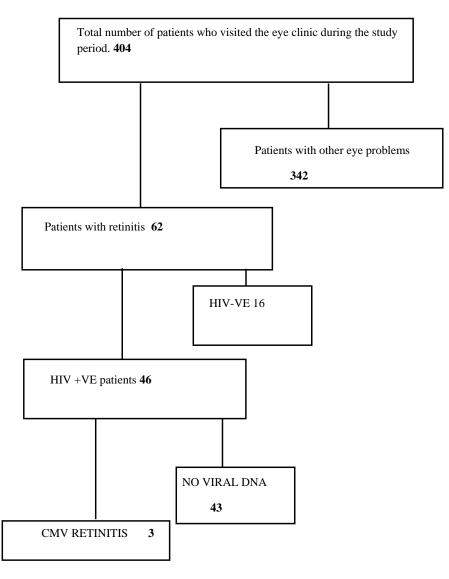

Figure 1. Flow chat of study selection process and results.

patient with retinitis that attended the eye clinic. There were more females than males in the study with 71.7% of them HIV positive. The highest age group was 20 to 30 years with 28.3% HIV positive. Majority of samples collected were the eye swabs constituting 65.2% among HIV positive patients. The 3 patients with CMV retinitis (2 females and a male) (Table 3) had CD4 lymphocyte count levels above 250 per µl, which was the modal CD4 count (63%) among the HIV positive patients (Table 4). Eye swab sample was used in one of the patient while vitreous humour was used for the other two (Table 3).

DISCUSSION

This was a cross sectional study aimed at evaluating the prevalence of CMV retinitis among HIV patients with

retinitis. This study recorded a 6.5% prevalence for CMV retinitis which was relatively higher than most crosssectional studies done in Africa (Pathai et al., 2011). However the result was within the range of a reported prevalence rate (Kestelyn, 1999). The result was far lower than reported prevalence of a longitudinal study done in Togo (Balo et al., 1999). This was very much probably due to inherent deficiency in cross sectional study design in measuring the cumulative risk of CMV retinitis in HIV patients compared to longitudinal studies (Hodge et al., 2004; Heiden et al., 2007).

This study had more female in contrast to some studies that had more male (Pathai et al., 2011; Tran et al., 2003). This trend of female preponderance was seen among HIV positive patients and HIV patients with CMV retinitis in this study. This was probably due to higher number of females in the national prevalence of adult (15 to 49

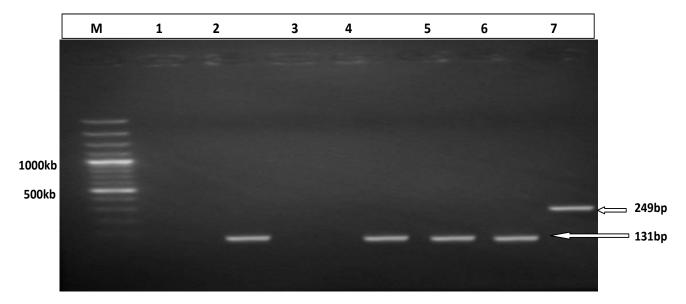

Figure 2. a 2% gel electropherogram for positive CMV group. Key: M= Molecular marker. Lane 1=Negative control; Lane 2= CMV; Lane 3= vtm23;Lane 4 = 4 CMV. Lane 5 = CMV (repeat of lane4); Lane 6= CMV; Lane 7=positive control (HHV6)

Characteristics	HIV+VE (n = 46)			
Sex	(=)			
Male	13			
Female	33			
Age (years)				
<20	3			
20-30	13			
31-40	10			
41-50	8			
51-60	8			
>60	4			
Specimen collection technique				
Vitreous humour	16			
Eye swab	30			
Herpes virus				
CMV	3			
EBV	0			
HSV	0			

Table 2. Characteristics of patients

attending eye clinic with retinitis.

years) patients in Ghana (Ghana AIDS Commission, 2013). CMV retinitis was only seen among HIV positive patients and none seen in HIV negative patients. Increase risk of CMV retinitis among HIV has been seen

in some studies (Hodge et al., 1998; Bowen et al., 1997; Moosa and Coovadia, 1997). However, most individuals are seropositive to CMV, being exposed to the virus at an early age (Urwijitaroon et al., 1992; Liu et al., 1992; Adjei, et al., 2006). More so in Ghana, CMV is hyperedemic (Adjei et al., 2006). Therefore, routine eye and/or retinal examination by a trained health care giver or specialist ophthalmologist should be practiced so as to treat this and any other ocular complications of HIV at an early stage.

CMV retinitis has been seen in HIV positive persons with CD4 counts below 50 cells/µl (Kuppermann et al., 1993). The 3 patients in this study with CMV retinitis had CD4 count above 250 cells/µl. CMV retinitis has been reported in HIV positive patients with CD4 count above 50 cells/ µl in a clinical trial study (Jacobson et al., 1997). This clinical trial study noticed that despite commencement of highly active antiretroviral therapy (HAART) and improvement of CD4 counts, CMV retinitis still occurred. Our present study has the limitation of not providing the details of HAART in the HIV positive patients.

Conclusion

This study provided the prevalence of CMV retinitis among HIV positive patient. This was however a prevalence obtained in Korle-Bu Teaching Hospital of Ghana. This might not be a true representation of CMV retinitis among HIV patients as only a longitudinal study taking into account the dynamics of HAART and CD4 counts in these patients can give the true incidence of CMV retinitis. Table 3. HIV positive patients with CMV retinitis.

Gender	Age	Sample collected	CD4 Cell count/µl
Female	30	Eye swab	455
Male	28	Vitreous humour	295
Female	45	Vitreous humour	513

Table 4. CD4 cell counts in 46 HIV/AIDS Patients.

CD4+ lymphocyte count (per µl)	Frequency	Percentage
≥ 250	29	63.0
150 – 200	10	21.7
100 – 150	2	4.4
50 – 100	4	8.7
≤ 50	1	2.2

Limitation

The use of both Vitreous humour and Eye swab samples was a limitation of this study.

Conflict of Interests

The authors have not declared any conflict of interests.

ACKNOWLEDGMENTS

We thank all the individuals who consented to participate in this study. Also, we are grateful to the staff of the Department of Microbiology, School of Medicine, University of Ghana for their technical support.

REFERENCES

- Adjei AA, Armah HB, Narter-Olaga EG (2006). Seroprevalence of cytomegalovirus among some voluntary blood donors at the 37 military hospital, Accra, Ghana. Ghana Med. J. 40(3).
- Balo KP, Amoussou YP, Bechetoille A, Mihluedo H, Djagnikpo PA, Akpandja SM, Banla M (1999). Cytomegalovirus retinitis and ocular complications in AIDS patients in Togo. J. Fr. Ophtalmol. 22(10):1042-1046.
- Bowen FE, Sabin CA, Wilson P, Griffiths PD, Davey CC, Johnson MA, Emery VC (1997). Cytomegalovirus (CMV) viraemia detected by polymerase chain reaction identifies a group of HIV-positive patients at high risk of CMV disease. Aids 11(7):889-893.
- Drew WL (2003). Cytomegalovirus disease in the highly active antiretroviral therapy era. Curr. Infect. Dis. Rep. 5(3):257-265.
- Gallant JE, Moore RD, Richman DD, Keruly J, Chaisson RE, Zidovudine Epidemiology Study Group (1992). Incidence and natural history of cytomegalovirus disease in patients with advanced human immunodeficiency virus disease treated with zidovudine. J. Infect. Dis. 166(6):1223-1227.
- Ghana AIDS Commission (2013) Ghana National HIV and AIDS, STI Policy. Ghana AIDS Commission. Available at:

http://ghanaids.gov.gh/gac1/aids_info.php Accessed February 13, 2016.

- Guex-Crosier Y, Rochat C, Herbort CP (1997). Necrotizing herpetic retinopathies A spectrum of herpes virus-induced diseases determined by the immune state of the host. Ocul. Immunol. Inflamm. 5(4):259-266.
- Heiden D, Ford N, Wilson D, Rodriguez WR, Margolis T, Janssens B, Sabapathy K (2007). Cytomegalovirus retinitis: the neglected disease of the AIDS pandemic. PLoS Med 4(12):e334.
- Hodge WG, Boivin JF, Shapiro SH, Lalonde RG, Shah KC., Murphy BD, Diaz-Mitoma F (2004). Laboratory-based risk factors for cytomegalovirus retinitis. Can. J. Ophthalmol. 39(7):733-745.
- Hodge WG, Seiff SR, MargolisTP (1998). Ocular opportunistic infection incidences among patients who are HIV positive compared to patients who are HIV negative. Ophthalmology 105(5):895-900.
- Jabs DA, Green WR, Fox R, Polk BF, Bartlett JG (1989). Ocular manifestations of acquired immune deficiency syndrome. Ophthalmology 96(7):1092-1099.
- Jacobson MA., Zegans M, Pavan PR, O'Donnell JJ, Sattler F, Rao N, Pollard R (1997). Cytomegalovirus retinitis after initiation of highly active antiretroviral therapy. Lancet 349(9063):1443-1445.
- Kestelyn P (1999). The epidemiology of CMV in Africa. Ocul. Immunol. Inflamm. 7:173-177.
- Kuppermann BD, Petty JG, Richman DD, Mathews WC, Fullerton SC, Rickman LS. Freeman WR (1993). Correlation Between CD4+ Counts and Prevalence of Cytomegalovirus Retinitis and Human Immunodeficiency Virus--related Noninfectious Retinal Vasculopathy in Patients With Acquired Immunodeficiency Syndrome. Am. J. Ophthalmol. 115(5):575-582.
- Liestøl K, Goplen AK, Dunlop O, Bruun JN, Brantsæter AB (2002). CMV disease in AIDS patients: incidence of CMV disease and relation to survival in a population-based study from Oslo. Scand. J. infect. Dis. 34(1):50-55.
- Liu Z, Wang E, Taylor W, Yu H, Wu T, Wan, Z, Sackett, D (1990). Prevalence survey of cytomegalovirus infection in children in Chengdu. Am. J. Epidemiol. 131(1):143-150.
- Moosa MYS, Coovadia YM (1997). Cryptococcal meningitis in Durban, South Africa: a comparison of clinical features, laboratory findings, and outcome for human immunodeficiency virus (HIV)-positive and HIV-negative patients. Clin. Infect. Dis. 24(2):131-134.
- Pathai S, Gilbert C, Weiss HA, McNally M, Lawn SD (2011). Differing spectrum of HIV-associated ophthalmic disease among patients starting antiretroviral therapy in India and South Africa. Trop. Med. Int. Health 16(3):356-359.
- Resnikoff S, Felch W, Gauthier TM, Spivey B (2012). The number of ophthalmologists in practice and training worldwide: a growing gap

despite more than 200 000 practitioners. Br. J. Ophthalmol. 96(6):783-787.

- Tran THC, Rozenberg F, Cassoux N, Rao NA., LeHoang P, Bodaghi B (2003). Polymerase chain reaction analysis of aqueous humour samples in necrotising retinitis. Br. J. Ophthalmol. 87(1):79-83.
- Urwijitaroon Y, Teawpatanataworn S, Kitjareontarm A (1992). Prevalence of cytomegalovirus antibody in Thai-northeastern blood donors. Southeast Asian J. Trop. Med. Public Health 24:180-182.
- Wallace JM, Hannah J (1987). Cytomegalovirus pneumonitis in patients with AIDS. Findings in an autopsy series. CHEST J., 92(2):198-203.
- Yust I, Fox Z, Burke M, Johnson A., Turner D, Mocroft A, Kirk O (2004). Retinal and extraocular cytomegalovirus end-organ disease in HIVinfected patients in Europe: a EuroSIDA study, 1994–2001. Euro. J. Clin. Microbiol. Infect. Dis. 23(7):550-559.